CASE REPORT Open Access

Thoracoscopic surgery for atrial fibrillation in a patient with persistent left superior vena cava: a case report



Go Seimei^{1*}, Takahashi Shinya¹, Ohtsuka Toshiya² and Takasaki Taiichi¹

Abstract

Background A persistent left superior vena cava (PLSVC) is an anomaly of the thoracic venous system that flows into the right atrium via an enlarged coronary sinus. When performing pulmonary vein isolation and left atrial appendage closure, the PLSVC can interfere with the procedure. We have performed thoracoscopic surgery on such a patient and would like to share our experience.

Case presentation The patient is a 70-year-old male with a 1-year history of repeated tachycardia with chest discomfort due to paroxysmal atrial fibrillation. Contrast-enhanced computed tomography revealed the presence of a PLSVC that flows into the right atrium. The hepatic vein flows directly into the right atrium, whereas the inferior vena cava enters the thoracic cavity next to the descending aorta and flows into the parazygous vein and PLSVC. We performed thoracoscopic stapler closure of the left atrial appendage and epicardial clamp-isolation of the pulmonary veins and the PLSVC. There was concern that the PLSVC would interfere with the visual field needed to perform the procedure. We carefully removed the adhesions to the surrounding tissue and provided mobility to the PLSVC and expanded it ventrally. As a result, the procedure could be performed safely and without complications.

Conclusions Our results demonstrate that in cases where catheter ablation is difficult for anatomical reasons, thoracoscopic stapler closure of the LAA and epicardial clamp-isolation of pulmonary veins may be a viable option.

Keywords PLSVC, Stapler closure of LAA, PV isolation

Background

A persistent left superior vena cava (PLSVC) is an anomaly of the thoracic venous system that flows into the right atrium via an enlarged coronary sinus. When performing pulmonary vein isolation and left atrial appendage closure, the PLSVC can interfere with the procedure. In this case, we performed thoracoscopic stapler closure of the

left atrial appendage (LAA) and epicardial clamp-isolation of pulmonary veins in a patient with visceral retroversion below the diaphragm and PLSVC.

Case presentation

The patient is a 70-year-old male with a 1-year history of repeated tachycardia with chest discomfort due to paroxysmal atrial fibrillation. He was referred to our cardiology department for treatment. Contrast-enhanced computed tomography revealed the presence of a PLSVC that flows into the right atrium (Fig. 1(A)). The hepatic vein flows directly into the right atrium (Fig. 1(B)), whereas the inferior vena cava enters the thoracic cavity next to the descending aorta and flows into the parazygous vein and PLSVC (Fig. 1(C)). Abdominal organs such as the liver,

go55@hiroshima-u.ac.jp

² Department of Cardiovascular Surgery, NewHeart Watanabe Institute, Tokyo, Japan



© The Author(s) 2023. **Open Access** This article is licensed under a Creative Commons Attribution 4.0 International License, which permits use, sharing, adaptation, distribution and reproduction in any medium or format, as long as you give appropriate credit to the original author(s) and the source, provide a link to the Creative Commons licence, and indicate if changes were made. The images or other third party material in this article are included in the article's Creative Commons licence, unless indicated otherwise in a credit line to the material. If material is not included in the article's Creative Commons licence and your intended use is not permitted by statutory regulation or exceeds the permitted use, you will need to obtain permission directly from the copyright holder. To view a copy of this licence, visit http://creativecommons.org/licenses/by/4.0/. The Creative Commons Public Domain Dedication waiver (http://creativecommons.org/publicdomain/zero/1.0/) applies to the data made available in this article, unless otherwise stated in a credit line to the data.

^{*}Correspondence: Go Seimei

^T Department of Cardiovascular Surgery, Hiroshima University Hospital, Kasumi 1-2-3, Minamiku Hiroshima-City, Hiroshima, Japan

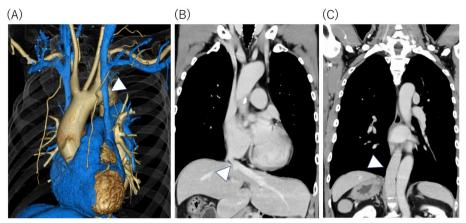

Fig. 1 (A) Contrast-enhanced computed tomography showed the presence of the PLSVC (triangular arrow) that flows into the right atrium. (B) The hepatic vein (triangular arrow) flows directly into the right atrium. (C) The inferior vena cava (triangular arrow) enters the thoracic cavity next to the descending aorta and flows into the parazygous vein and PLSVC

spleen, and stomach were viscerally retroverted. Because of these anatomical anomalies, it was determined that endocardial ablation by catheters would be difficult. As the patient wanted aggressive treatment instead of drug therapy, he was referred to our department for surgery.

Under general anesthesia via a double-lumen endotracheal tube that allows for a hemi pulmonary collapse, the patient was placed in the supine position with his hands pulled down behind his back. Transesophageal echocardiography confirmed that there were no clots in the LAA that could cause procedure-related thromboembolism. Thoracoscopic procedures were completed through four ports in each side. The pericardium was incised on its dorsal side with attention to the transverse nerve. When the pericardiotomy was expanded ventrally, a thick PLSVC was observed in the front of the visual field. The PLSVC was gently lifted to avoid damaging it, and the dissection was performed cephalad. An adhesion was found between the left pulmonary artery and the PLSVC.

The degree of adhesion was moderate, which could not be removed with blunt detachment and required an electrocautery scalpel to remove it. After ensuring that the root of the LAA was fully exposed, the LAA was closed with an automatic cut-and-staple device (ECHELON FLEX Stapler 60 mm, ETHICON, USA) (Fig. 2(A)). The endoscope revealed a partial residual LAA on the cephalic side, which was closed by tightening the residual with a device (Endloop PDS2, ETHICON, USA). Next, the left pulmonary vein (PV) was taped, and a radiofrequency bipolar epicardial coagulator (Isolator Synergy Clamps, Atricure, USA) was inserted from the caudal side toward the cephalic side. The PLSVC was entered into the clamp and bitted with the clamp device with the left PVs, and then the PV isolation was conducted (Fig. 2(B)). Next, we moved to the right side to isolate the right PVs with the same method. The operation was uneventfully completed in 145 min. Warfarin was resumed the day after the operation and is planned to discontinue 1 month later. The

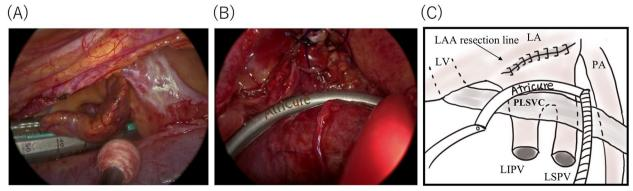

Fig. 2 (A) After ensuring that the root of the LAA was fully exposed, the LAA was closed with an automatic cut-and-staple device. (B) The PLSVC was entered into the clamp and bitted with the clamp device with the left PVs, and then the PV isolation was conducted. (C) This illustrates (B)

patient did well postoperatively and had no atrial fibrillation and was discharged from our hospital 6 days after the operation. This patient is currently being monitored as an outpatient and is doing well with no recurrence of atrial fibrillation.

Discussion and conclusions

According to the guidelines of the Japanese Cardiology Society, catheter ablation therapy for drug-resistant paroxysmal atrial fibrillation is class 1a [1]. However, catheter ablation treatment was difficult in this case due to the presence of a PLSVC, visceral retroversion, and abnormal venous run. Nevertheless, as the patient strongly desired a therapeutic procedure, we chose a surgical procedure. To minimize the invasiveness, we selected a port access thoracoscopic procedure developed from a mini thoracotomy procedure invented by Dr. Wolf and Dr. Ohtsuka [2, 3]. This method has been reported to have good midterm outcomes [4]. There was concern that the PLSVC would interfere with the visual field needed to perform the procedure. We carefully removed the adhesions to the surrounding tissue and provided mobility to the PLSVC and expanded it. As a result, the procedure could be performed safely. Dr. Gao and colleagues reported that ablation aiming for PLSVC isolation is required in most patients because recurrence of atrial arrhythmia after catheter ablation is relatively common [5]. In this case, the PLSVC was ablated together because it ran close to the left PVs and was in a position to be clamped simultaneously by the ablation device.

Surgical treatment of atrial fibrillation in patients with PLSVC, visceral retroversion, and venous malrotation is uncommon. We performed an operation on a patient with these anatomical anomalies safely. Our results demonstrate that in cases where catheter ablation is difficult for anatomical reasons, the thoracoscopic stapler closure of the LAA and epicardial clamp-isolation of pulmonary veins may be a viable option.

Authors' contributions

All authors contributed the patient's treatment. The authors read and approved the final manuscript.

Funding

None.

Availability of data and materials

There are no additional data to disclose.

Declarations

Ethics approval and consent to participate

This study was approved by Ethics Committee of our hospital.

Consent for publication

Consent for publication of this manuscript was obtained from the patient.

Competing interests

The authors declare that they have no competing interests.

Received: 26 April 2023 Accepted: 18 July 2023 Published online: 01 August 2023

References

- Ono K, Iwasaki Y, Akao M, et al. JCS/JHRS 2020 guideline on pharmacotherapy of cardiac arrhythmias. J Arrhythm. 2022;38:833–973.
- Wolf RK, Schneeberger EW, Osterday R, et al. Video-assisted bilateral pulmonary vein isolation and left atrial appendage exclusion for atrial fibrillation. J Thorac Cardiovasc Surg. 2005;130:797–802.
- Ohtsuka T, Ninomiya M, Nonaka T, Hisagi M, Ota T, Mizutani T. Thoracoscopic stand-alone left atrial appendectomy for thromboembolism prevention in non-valvular atrial fibrillation. J Am Coll Cardiol. 2013;62:103–7.
- Ohtsuka T, Nonaka T, Hisagi M, Ninomiya M, Masukawa A, Ota T. Thoracoscopic stapler-and-loop technique for left atrial appendage closure in nonvalvular atrial fibrillation: mid-term outcomes in 201 patients. Heart Rhythm. 2018;15:1314–20.
- Gao MY, Bian Y, Huang LH, et al. Catheter ablation for atrial fibrillation in patients with persistent left superior vena cava: case series and systematic review. Front Cardiovasc Med. 2022;9:1015540.

Publisher's Note

Springer Nature remains neutral with regard to jurisdictional claims in published maps and institutional affiliations.

Ready to submit your research? Choose BMC and benefit from:

- fast, convenient online submission
- $\bullet\;$ thorough peer review by experienced researchers in your field
- rapid publication on acceptance
- support for research data, including large and complex data types
- gold Open Access which fosters wider collaboration and increased citations
- maximum visibility for your research: over 100M website views per year

At BMC, research is always in progress.

Learn more biomedcentral.com/submissions

